

E-ISSN: 2582-2160 • Website: www.ijfmr.com • Email: editor@ijfmr.com

Prosthetic Rehabilitation of a Patient with Maxillary and Mandibular Intraoral Defects Due to Mucormycosis

Dr Sana Sultan¹, Dr Puja Hazari², Dr Naveen S Yadav³, Dr Reshum Mishra⁴, Dr Anjali Raval⁵

^{1,4,5}PG Resident, People's Dental Academy, Madhya Pradesh, India ^{2,3}Professor, People's Dental Academy, Madhya Pradesh, India

Abstract

Inborn or acquired abnormalities of the palate and contiguous structures need special prosthesis for proper intra oral rehabilitation. The Glossary of Prosthodontic Terms defines obturator as "a maxillofacial prosthesis used to close a congenital or acquired tissue opening, primarily of the hard palate and/or contiguous alveolar/soft tissue structures". This article presents a simplified technique for fabrication of dentures in anatomically compromised arches, wherein a hollow maxillary denture with obturator and an internally weighted mandibular partial denture is given using a cast metal insert in a processed denture base.

Keywords: Hollow Denture, Obturator, Internally weighted dentures, Resorbed ridge

INTRODUCTION

Severe resorption of the mandibular alveolar ridge leads to instability and discomfort of the conventional acrylic resin denture. Grunewald introduced gold as the metal of choice for the resorbed mandibular residual ridge. He compared the weight of the average gold base with the weight of the teeth and bone lost through extraction and extensive resorption and suggested a gold base of approximately 16dwt (25g) dwt [Dead weight tonnage]. [20dwt =31.104gms] for the average-sized mandible 14. Utilizing a cast lower denture base and sufficient base extension will help to address these shortcomings.

This article presents a simplified technique for fabrication of dentures in anatomically compromised arches, wherein a hollow maxillary denture with obturator and an internally weighted mandibular partial denture is given using a cast metal insert in a processed denture base



E-ISSN: 2582-2160 • Website: www.ijfmr.com • Email: editor@ijfmr.com

CASE REPORT

A52-year-oldmalepatientvisited DepartmentofProsthodontics, People's Dental Academy, Bhopal with the chief complaint of difficulty in chewing,nasal regurgitation of fluids, compromised esthetics, disharmony,anddifficultyinspeechwithnasaltwanginhisvoice. Patient provided with a history of post covid-19 mucormycosis infection and surgical removal of the tissue.

Extra oralexaminationrevealedgrossfacialasymmetrywithdepressed left malar region (Figure 1). On intraoral examination an oroantral defect on the left side of maxillary arch involving part of left buccal vestibule with all the maxillary teeth missing was observed (Figure 2) and left hemialveolectomy (Figure 4) of mandible with the hard and taught labial and buccal tissue on the same side was observed (Figure 3). Ahollowdenture with obturator in maxillary arch was planned, since the weight of the obturator leads to lose of retention and discomfort for the patient and as the mandibular ridge was highly resorbed an internally weighted mandibular partial denture was planned for the prostheticrehabilitationofthispatient.



Figure1:Extra oralexamination

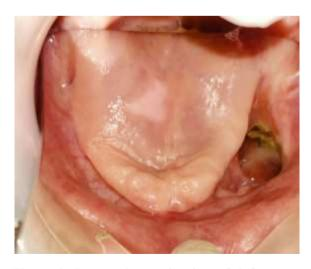

Figure 2: Intraoral examination of defect area



E-ISSN: 2582-2160 • Website: www.ijfmr.com • Email: editor@ijfmr.com

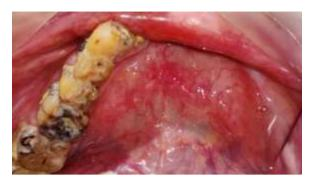

Figure 3: Intraoral examination of mandible

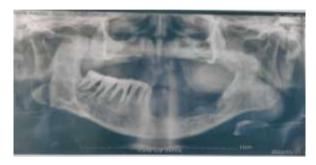

Figure 4: Orthopantomogram of patient

PROCEDURE

A preliminary impression of upper and lower arch was made using irreversible hydro-colloid (Zelgan 2002 dust-free easy mixing, DENTSPLY IndiaPvt.Ltd.,Haryana). The custom traywas fabricated using auto polymerizing acrylicres in (self-cure acrylic repairmaterial, DENTSPLY IndiaPvt.Ltd., India), and bordermolding was carried out using green stick impression compound (DPIP innacle, tracing stick, Dental Products of India, Mumbai). Final impression was made with light viscosity additionsilicone impression material (Reprosil, DENTSPLY Caulk, USA) as shown in (Figure 5) and the master cast was fabricated using die stone (Kalstone, Kalabhai Karson Pvt. Ltd., India). The undesirable under cuts present in the defect were blocked out by wax.

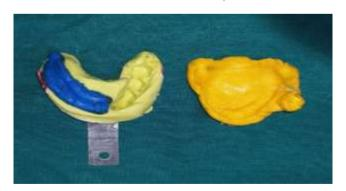

Figure 5- Final impression of maxillary and mandibular arch

To fabricate the casting metal alloy piece the mandibular cast was blocked out with pattern wax and duplicated in agar-agar material. Investment material was poured to get the refractory cast. Casting was done to get the piece of metal which will be inserted into the mandibular denture while curing. Using heat polymerizing acrylic resin, a denture record base was prepared incorporating the previously made metal piece and wax occlusal rim was made over it. Orientation jaw relation was thenrecorded and transferred to



E-ISSN: 2582-2160 • Website: www.ijfmr.com • Email: editor@ijfmr.com

asemi adjustablearticulator and was mounted in centric relation. Selectionandarrangementofteethweredone and try-in was performed on the patient. The mandibular denture was packed with the casted metal piece in it and cured.

A 1.5mm thick soft thermoplastic sheet was adapted to maxillary teeth arrangement which was checked in the patient's mouth while try-in as a reference guide, and a wax block was made in this and refrigerated for few hours to make the maxillary denture hollow. Flasking and dewaxing procedures were carried out. During the packing procedure of maxillary denture the defect area was first loaded and packed with heat polymerizing acrylicres in with a thin plastic sheet in between the counter parts of flask. At the time of trial closure, the previously fabricated wax block was placed and cross checked with the thermoplastic guide (Figure 6), finally thewholeareawasloadedwithheatpolymerizing acrylic resin and curing was done, After the fabrication of the maxillary denture, a hole was made to eliminate the wax and later the hole was packed with self polymerizing acrylic resin, followed by finishing and polishing, and the procedures werecarried out in a conventional manner (Figure 7 and 8).

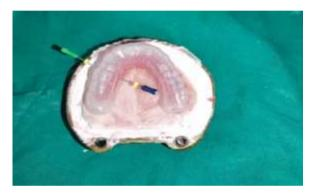

Figure 6- Correct placement of wax

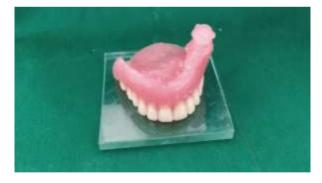

Figure 7- Maxillary denture with obturator

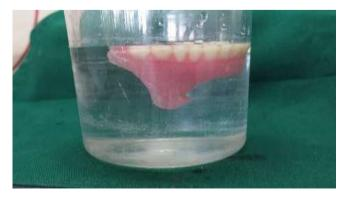

Figure 8- Hollow maxillary denture



E-ISSN: 2582-2160 • Website: www.ijfmr.com • Email: editor@ijfmr.com

Since the ridge was resorbed, the maxillary denture was lined by chairside permanent soft liner (mollosil relining material, detaxgermany) so as to incorporate the undercuts for the retention without harming the underlining sensitive tissue. first the adhesive was applied then the soft silicone material was applied to the intaglio surface of denture and placed in patient's mouth as per instruction given with product. after polishing and finishing the varnish is applied with the painting brush (Figure 9).

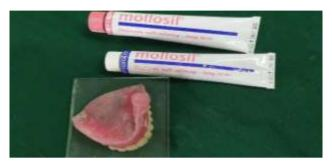

Figure 9- Permanent soft liner

Finally, the obturator prosthesis was inserted in the patient mouth (Figure 10). Patient was happy and satisfied with his improved function, speech, and esthetics.



Figure 10- Post-op front profile of the patient

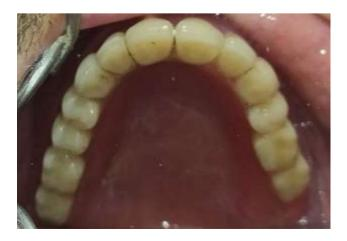

Figure 11- Maxillary denture intra oral view



E-ISSN: 2582-2160 • Website: www.ijfmr.com • Email: editor@ijfmr.com

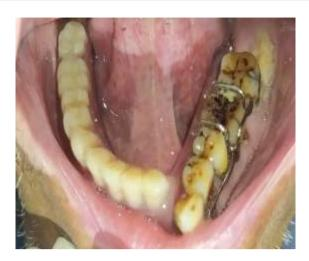

Figure 12- Mandibular partial denture intra oral view

DISCUSSION

Nevertheless, it has been demonstrated that making an obturator lighter is advantageous when restoring a significant maxillofacial deformity. Given the extensive volume of the denture base material in prostheses provided to patients with large maxillofacial defects or severe residual ridge resorption, reduction in prosthesis weight may be achieved by making the denture base hollow.

The technique described in this article for the fabrication of the hollow bulb obturator was described by Janakirama Reddy Sridevi et al¹⁶. However, there are several methods available in the literature for the fabrication of the hollow bulb obturator. Matalon and LaFuente described the technique of adding sugar during processing of the obturator, which is later removed by drilling a hole in the superior surface and the hole is filled with autopolymerizing resin¹⁵. The opening can also be filled by using a non detachable screw cap. Fattore et al. used a variation of a double flask technique for obturator fabrication by adding heat polymerizing acrylic resin over the definitive cast and processing a minimal thickness of acrylic resin around the teeth using a different drag. Both portions of resin were then attached using heat-polymerized resin¹⁶.

CONCLUSION

Patients with large maxillectomy defects present a significant challenge for prosthetic rehabilitation. These patients' retention is substantially affected, which causes problems with speech and mastication.

Hollow maxillary complete denture considerably reduces the weight of the prosthesis which in turn prevents transmission of detrimental forces which would otherwise be transmitted from a conventional heavy prosthesis to the underlying tissues. Thus it helps to preserve underlying tissues and bone.

An ideal treatment option in situations of significantly resorbed anterior mandibular ridge is to reinforce the denture with a specially designed metal framework that is well suited to the ridge. This reinforcement will aid in resisting fracture of the resulting denture



E-ISSN: 2582-2160 • Website: www.ijfmr.com • Email: editor@ijfmr.com

REFERENCES

- 1. McAndrew KS, Rothenbergerb S, Minsley GE. An innovative investment method for the fabrication of a closed hollow obturator prosthesis. The Journal of prosthetic dentistry. 1998 Jul 1;80(1):129-32.
- 2. Kumar J, Azhagarasan NS, Ashwini R. Prosthetic Rehabilitation of Maxillectomy Defect with Cast Metal Framework and an Acrylic Hollow Bulb-A Case Report. Journal of Scientific Dentistry. 2014 Jun 1;4(1):38-45.
- 3. Patil PG, Patil SP. A hollow definitive obturator fabrication technique for management of partial maxillectomy. The journal of advanced prosthodontics. 2012 Nov 1;4(4):248-53.
- 4. Taylor TD. Clinical Maxillofacial Prosthetics ebook.
- 5. Filiz K. Obturator prostheses for hemimaxillectomy patients. Journal of oral rehabilitation. 2001;28(9):821-9.
- 6. Deogade SC, Mantri SS, Naitam D, Dube G, Gupta P, Dewangan A. A direct investment method of closed two-piece hollow bulb obturator. Case reports in dentistry. 2013 Jun 27;2013.
- 7. Buzayan MM, Ariffin YT, Yunus N. Closed Hollow Bulb Obturator—One- Step Fabrication: A Clinical Report. Journal of prosthodontics. 2013 Oct;22(7):591-5.
- 8. Chalian VA, Barnett MO. A new technique for constructing a one-piece hollow obturator after partial maxillectomy. The Journal of Prosthetic Dentistry. 1972 Oct 1;28(4):448-53.
- 9. Worley JL, Kniejski ME. A method for controlling the thickness of hollow obturator prostheses. The Journal of prosthetic dentistry. 1983 Aug 1;50(2):227-9.
- 10. Phankosol P, Martin JW. Hollow obturator with removable lid. The Journal of Prosthetic Dentistry. 1985 Jul 1;54(1):98-100.
- 11. Kocacikli M, Yalug S, Yazicioglu H, Yilmaz C. Fabricating a hollow obturator with visible light- cured resin system. Journal of Prosthodontics: Implant, Esthetic and Reconstructive Dentistry. 2008 Oct;17(7):596-8.
- 12. Wu CW, Hung CC. An alternative method for fabrication of an open hollow obturator-case report. Journal of Dental Sciences. 2008 Jun 1;3(2):102-7.
- 13. WIĘCKIEWICZ W. Changes of thickness of the Erkodur thermoplastic foil obturator plate after deep pressing. Dent. Med. Probl. 2003;40(1):81-4.
- 14. Hazari P, Yadav M, Gaikwad A, Singh V, Somkuwar K. Internally weighted dentures: a treatment modality for severely resorbed mandibular ridge: a case report. Journal of Evolution of Medical and Dental Sciences. 2014 Sep 4;3(41):10374-9.
- 15. Prasadh S. The Hollow Maxillary Complete Denture-An Alternative Technique to remove the Silicone Putty. of. 2016;3:2
- 16. Sridevi JR, Kalavathy N, Jayanthi N, Manjula N. Techniques for fabricating hollow obturator: two case reports. SRM Journal of Research in Dental Sciences. 2014 Apr 1;5(2):143.